

---

PACIENTE: Esteban Alvarez Zuluaga

FECHA: 2024-02-02

EDAD: 19 años

1034988763

---

## CONCLUSIONES

Pepito Perez  
356238  
Ophthalmologist

Name: **ALVAREZ ZULUAGA, ESTEBAN** OD OS  
ID: 1034988763 Exam Date: 02-Feb-24 02-Feb-24 CZMI  
DOB: 03-Nov-05 Exam Time: 12:56 PM 12:57 PM  
Gender: Male Serial Number: 6000-11514 6000-11514  
Technician: Operator, Cirrus Signal Strength: 10/10 10/10



## ONH and RNFL OU Analysis: Optic Disc Cube 200x200 OD ● ● OS



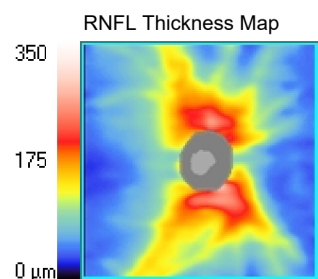

|                        | OD                    | OS                    |
|------------------------|-----------------------|-----------------------|
| Average RNFL Thickness | 113 μm                | 114 μm                |
| RNFL Symmetry          | 90%                   |                       |
| Rim Area               | 1.36 mm <sup>2</sup>  | 1.39 mm <sup>2</sup>  |
| Disc Area              | 1.67 mm <sup>2</sup>  | 1.63 mm <sup>2</sup>  |
| Average C/D Ratio      | 0.43                  | 0.37                  |
| Vertical C/D Ratio     | 0.41                  | 0.31                  |
| Cup Volume             | 0.078 mm <sup>3</sup> | 0.050 mm <sup>3</sup> |



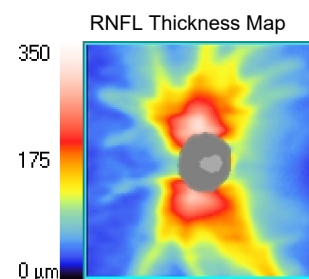

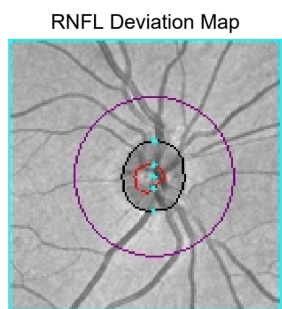

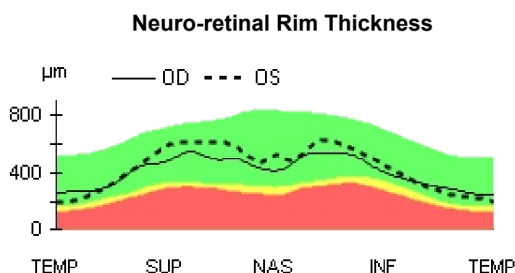

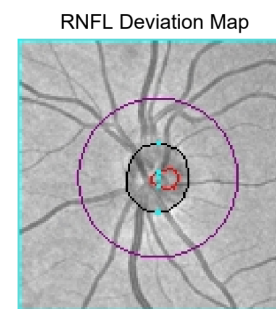

Disc Center(0.15,0.03)mm  
Extracted Horizontal Tomogram



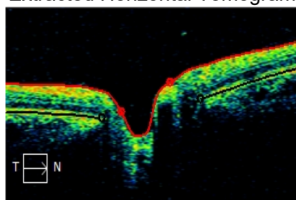

Disc Center(0.03,0.00)mm  
Extracted Horizontal Tomogram



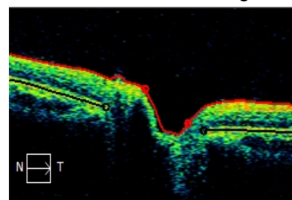

Extracted Vertical Tomogram



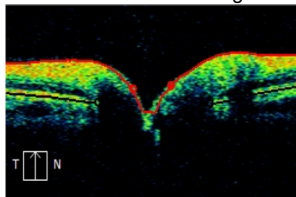

Extracted Vertical Tomogram



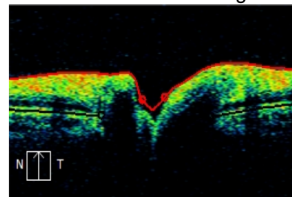

RNFL Circular Tomogram



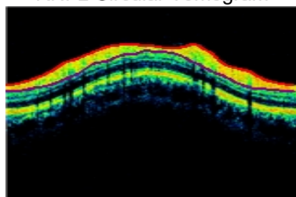

RNFL Circular Tomogram



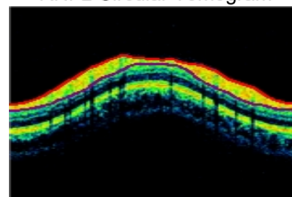

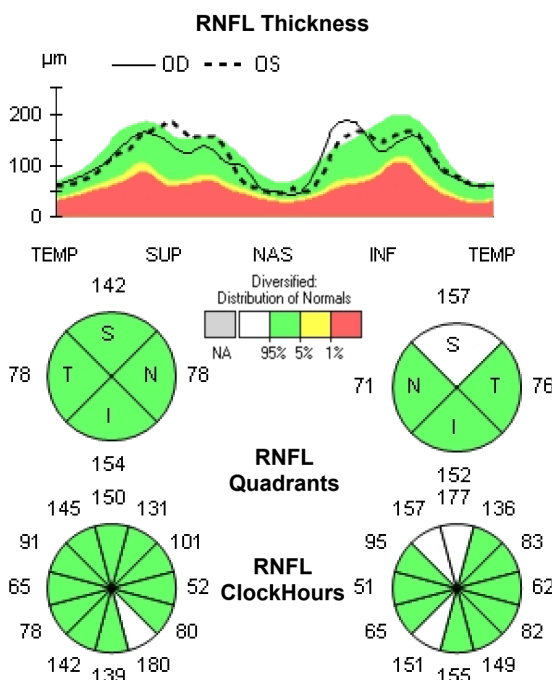

Comments

Doctor's Signature